4. 乳腺

- 【症例】 50代 女性
- 【既往歴】 乳管拡張、嚢胞性病変
- 【現病歴】 経過観察中にマンモグラフィーにて石灰化病変
針生検後、乳房部分切除術
- 【検体】 乳腺腫瘍捺印

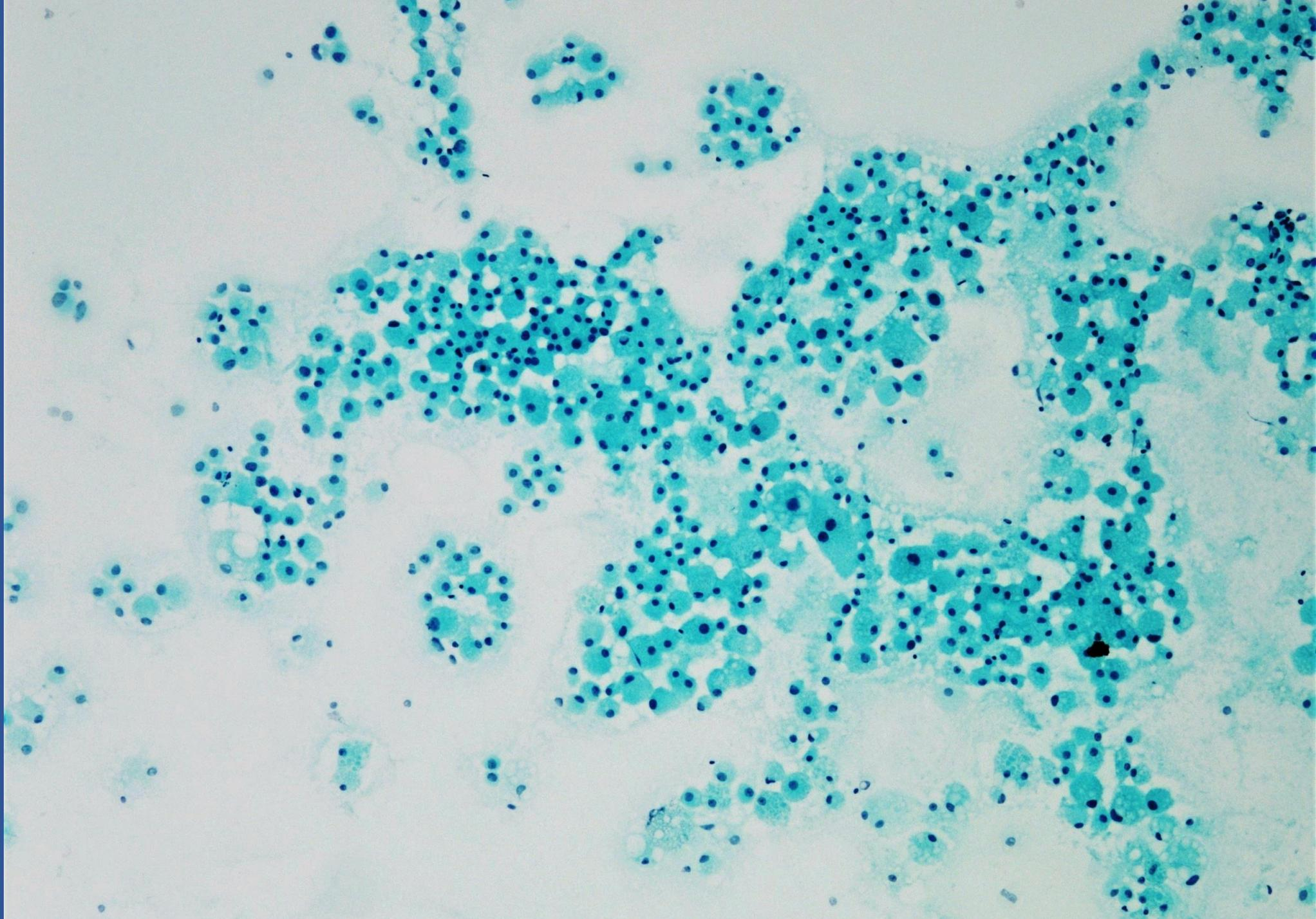

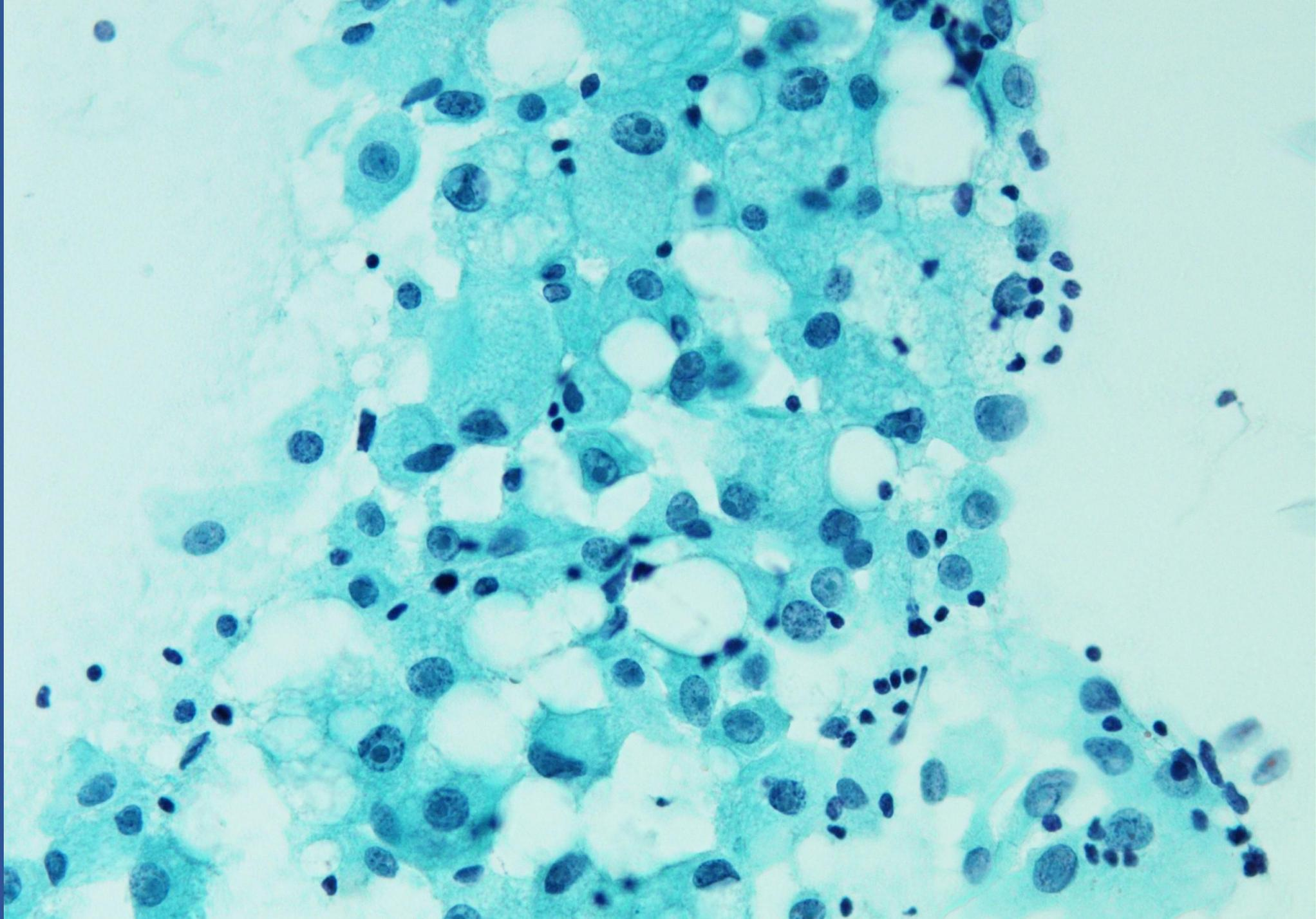

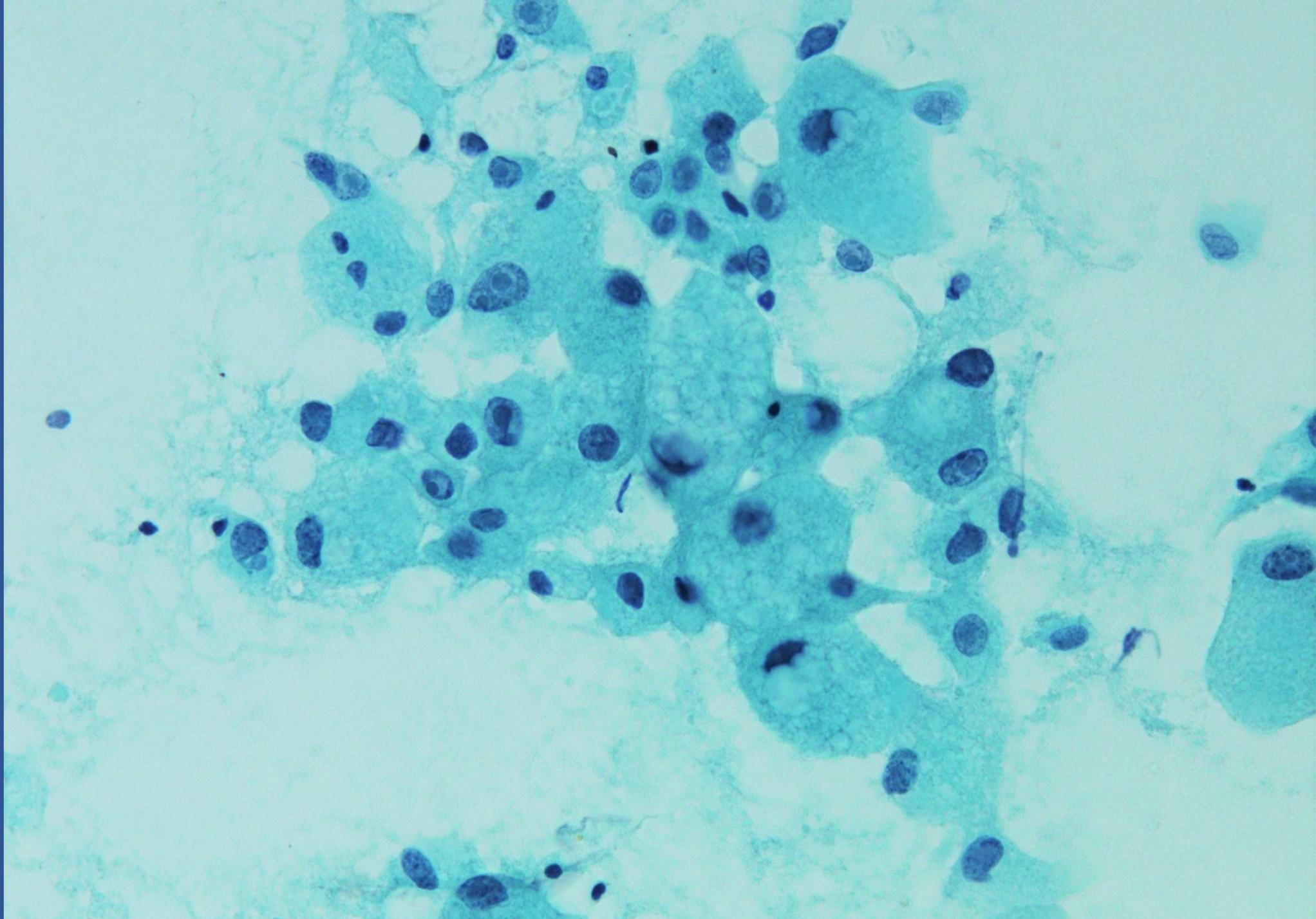

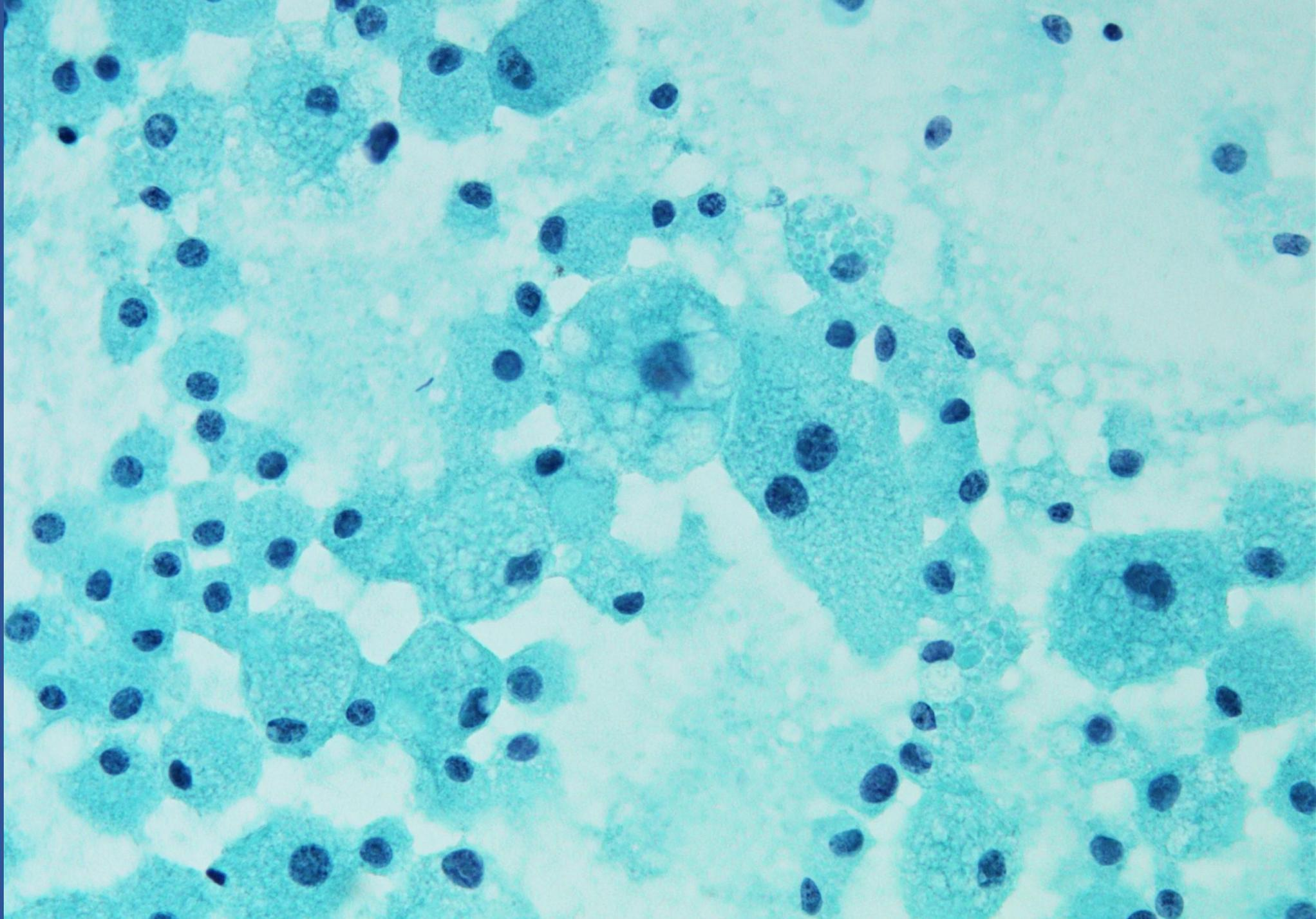

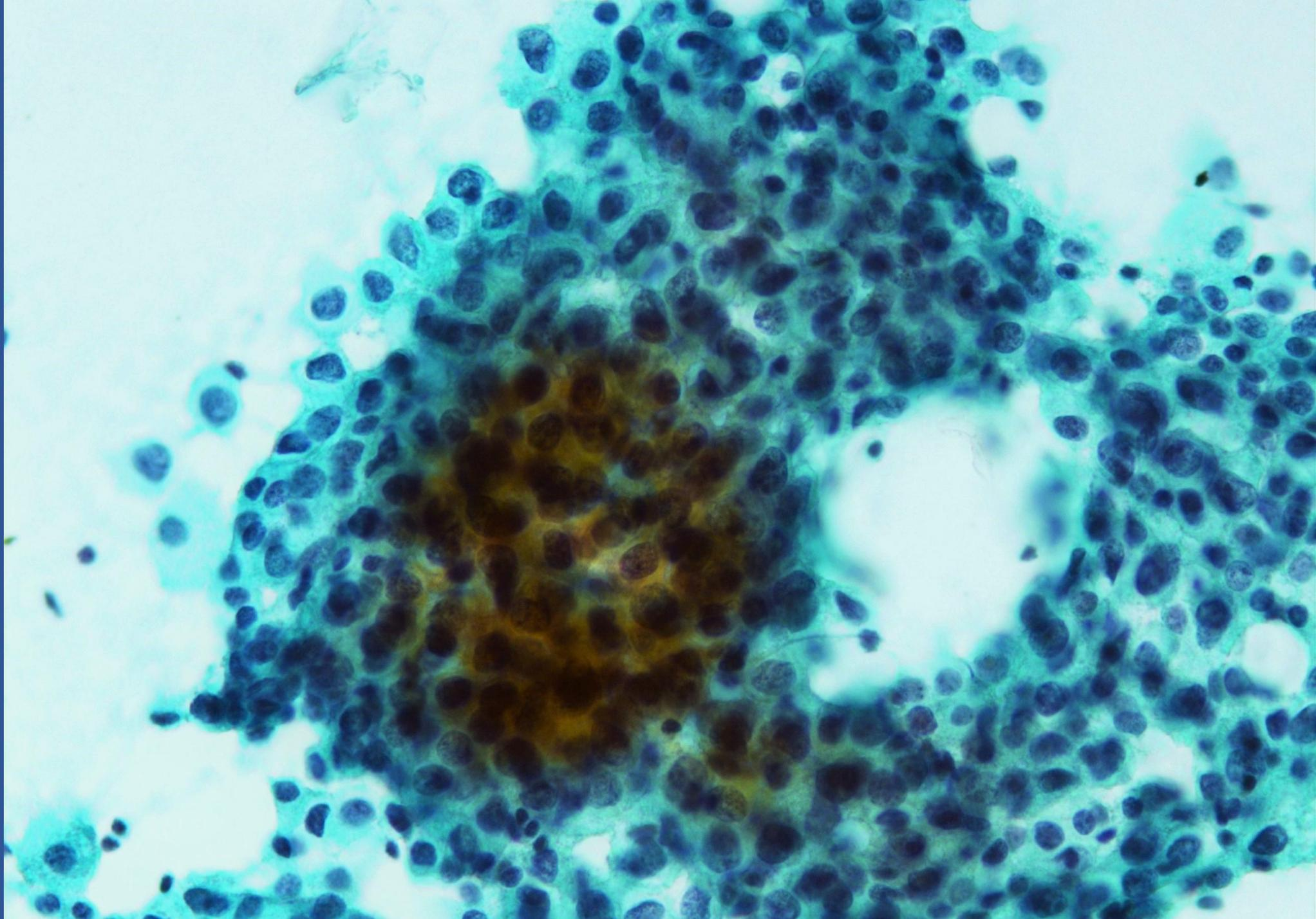

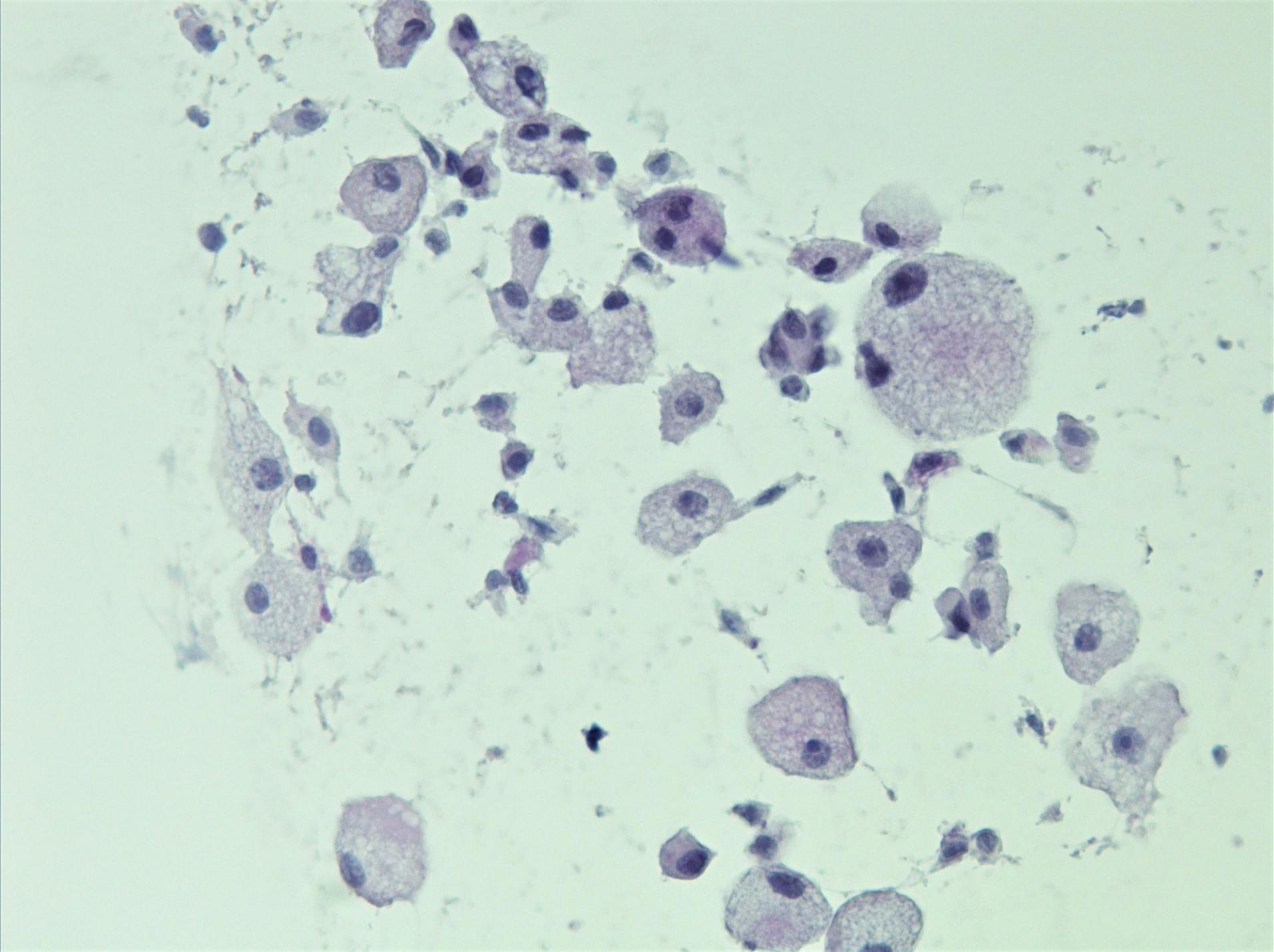

【選択肢】

1. 嚢胞
2. 顆粒細胞腫
3. 小葉癌
4. 脂質分泌癌
5. 腎癌の転移

